

## CASE REPORT

# Vulvar cancer in young woman—case report

Miloš Pantelić<sup>1,2,†</sup>, Branislava Baturan<sup>1,2,\*</sup>, Marko Stojić<sup>1,2</sup>,  
Ljiljana Mladenović-Segedi<sup>1,2</sup>, Milana Panjković<sup>1,2</sup>, Anita Krsman<sup>1,2</sup>

<sup>1</sup>Faculty of Medicine, University of Novi Sad, 21000 Novi Sad, Serbia

<sup>2</sup>Clinic of Gynecology and Obstetrics, University Clinical Center of Vojvodina, 21000 Novi Sad, Serbia

**\*Correspondence**

branislava.baturan@mf.uns.ac.rs  
(Branislava Baturan)

† These authors contributed equally.

**Abstract**

Vulvar cancer is rare with incidence of 45,240 new cases globally which account for 4% of all genitourinary tract neoplasma. It is considered as a postmenopausal disease, however incidence age has decreased over the years because of high prevalence of persistent high-risk human papillomavirus (hrHPV) infection. Vulvar cancer diagnosis in young women is challenging. Prompt and adequate diagnosis, and treatment can ensure the life quality. A 23 years old patient was admitted to Department of Operative Gynecology for treating malignant vulvar neoplasma. She was referred to our clinic for electrocauterization after being diagnosed of condylomata accuminata. Physical examination revealed vulva atrophy with smooth discolored skin patches on both sides. A 2 cm exophytic lesion was noted ~10 mm from clitoris on right labia majora. Multifocal biopsy was performed for suspect finding which proved invasive vulvar squamous keratinizing cancer. Positron emission tomography-computed tomography (PET/CT) scan showed individual lymph nodes on right inguinofemoral region which were moderately metabolically active. Wide excision of cancer was performed with unilateral inguinofemoral lymphadenectomy. Macroscopic evaluation of entire specimen depicted 2.4 × 2.2 × 0.5 cm HPV associated invasive vulvar squamous keratinizing cancer, vulvar high grade squamous intraepithelial lesion (vHSIL) or usual type vulvar intraepithelial neoplasia (uVIN3) and lichen sclerosis. Healthcare professionals in primary care centers should be adequately trained, aware of and familiar with vulvar malignancies in younger women despite their rarity. Early diagnosis can improve outcomes in vulvar cancer via reducing morbidity and mortality. The individualized surgical treatment is the preferred strategy for patients at present.

**Keywords**

Vulvar cancer; HPV infection; Young women; Lichen sclerosis

## 1. Introduction

Vulvar cancer is rare with global incidence of 45,240 new cases which account for 4% of all genitourinary tract neoplasma [1]. It is considered a postmenopausal women disease, however evidence shows incidence age being decreased over the years because of high prevalence of persistent high-risk human papillomavirus (hrHPV) infection [2]. There are two forms of vulvar squamous cell cancer having different pathogenetic mechanisms. The first form is associated with hrHPV infection and generally seen in younger women of 35–65 years' age. The second form is linked with chronic vulvar inflammatory epithelial condition, particularly the lichen sclerosis (LS), and normally seen among women in their 70 s [3]. Both forms are preceded by vulvar squamous intraepithelial lesions (vSIL), however HPV associated type is termed as high-grade SIL of vulva (vHSIL), formerly known as “vulvar intraepithelial neoplasia usual type” (uVIN), while that with dermatoses is termed as differentiated vulvar intraepithelial neoplasia (dVIN) [4]. Vulvar cancer appears as palpable lump

with symptoms of pruritis, irritation, pain, bleeding, vaginal discharge and dryness or dysuria [5]. The common sites are labia majora and clitoris. Vulvar cancer can spread locally, hematogenously, in inguinal and femoral lymph nodes, and the pelvic and paraaortic lymph nodes. Vulvar cancer diagnosis in young women is challenging. Early diagnosis and suitable treatment can ensure the life quality.

## 2. Case report

A 23 years old patient was admitted to Department of Operative Gynecology for treating malignant vulvar neoplasma. She had periodic episodes of mild pruritis of vulva for the last couple of years. She noticed a small lesion one year ago and thus went to the gynaecological department in Primary Health Care Centre. The lesion was conservatively treated with imiquimod topical cream but without improvement. She was diagnosed with condyloma acuminata at another primary gynaecological facility and referred to our clinic for electrocauterization. Her history revealed that she was an active smoker for the past eight

years smoking 20 cigarettes a day. She had more than five sexual partners and the first sexual intercourse was at 14 years' age. She was not vaccinated for HPV. Pap test was negative for intraepithelial lesion or malignancy (NILM), while HPV test was positive for hrHPV type 16. Physical examination depicted vulva atrophy with smooth discolored skin patches on both sides. A 2 cm exophytic lesion was noted ~10 mm from clitoris on right labia majora. The urethra or vagina had no involvement. Colposcopic findings of vagina and cervix were normal. Multifocal biopsy was performed due to suspect finding. Biopsy depicted invasive vulvar squamous keratinizing cancer and HPV associated high grade vSIL (uVIN3) with p16 positive in immunohistochemical analysis and wild type p53 gene. Pelvis magnetic resonance imaging (MRI) (Fig. 1) pointed out suspicious inguofemoral lymph nodes on both sides but predominantly on the right. PET/CT scan was then conducted.



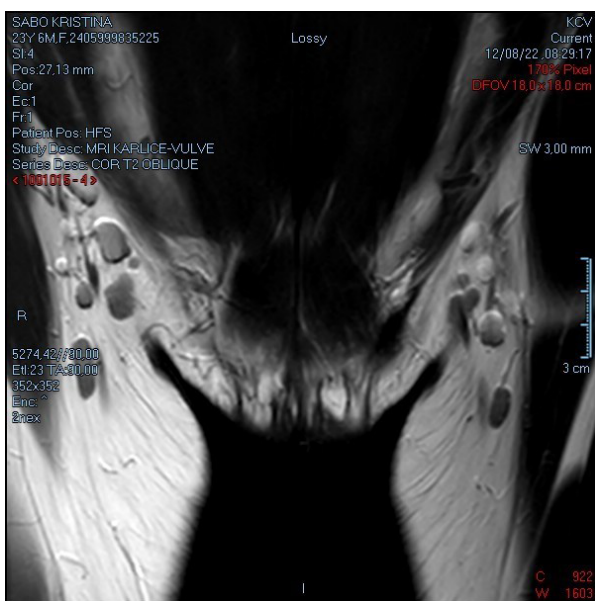

**FIGURE 1.** Pelvis MRI showing suspicious inguofemoral lymph nodes on both sides but predominantly on the right.

PET/CT scan (Fig. 2) showed metabolically active focus in right labia majora region corresponding to primary tumor deposit. There were individual lymph nodes on right inguofemoral region which were moderately metabolically active, while they were smaller without metabolic activity on the left side.

Wide excision of cancer was conducted with inguofemoral lymphadenectomy (Fig. 3). Macroscopic evaluation of entire specimen exhibited  $2.4 \times 2.2 \times 0.5$  cm HPV associated invasive vulvar squamous keratinizing cancer, vHSIL (uVIN3) and lichen sclerosus (Fig. 4). Margins were tumor-free with proximal margin 0.7 cm near clitoris and lateral margin 1.2 cm from well-defined lesion. The greatest invasion depth was 2.5 mm. Inguofemoral lymphadenectomy histological report depicted 10 lymph nodes with lymphadenitis chronica reactiva. Lymphovascular or perineural space involvement was not seen. According to the latest staging of the International Federation of Gynecology and Obstetrics (FIGO)



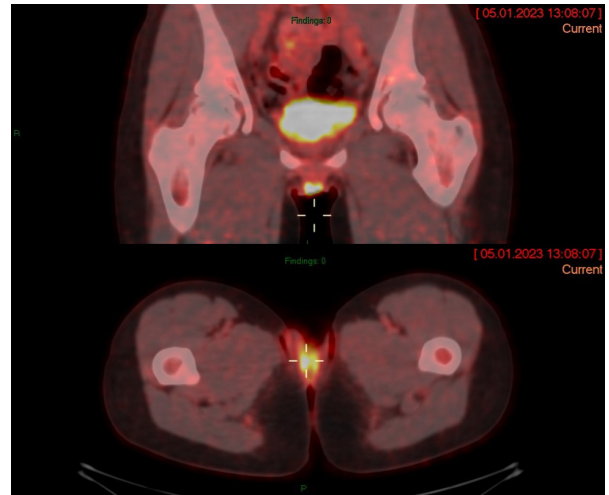

**FIGURE 2.** PET/CT scan with metabolically active focus in right labia majora region, and moderate metabolically active lymph nodes on right inguofemoral region.



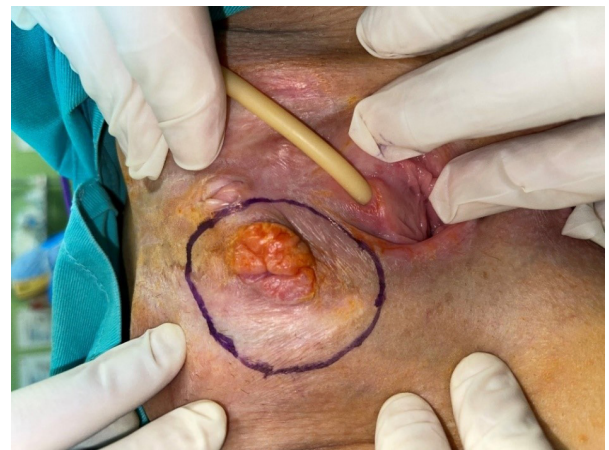

**FIGURE 3.** Marked planning for wide excision.



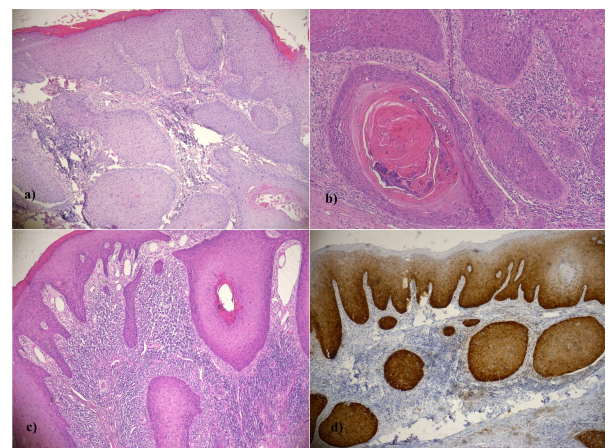

**FIGURE 4. Histomicrographs.** (a) Invasive squamous vulvar carcinoma-biopsy, HE  $\times 50$ . (b) Invasive squamous vulvar carcinoma-resection specimen, HE  $\times 100$ . (c) Invasive squamous vulvar carcinoma-resection specimen, 50 $\times$  HE. (d) Invasive squamous vulvar carcinoma-resection specimen, 50 $\times$  HE.

it was stage Ib [6]. Postoperative course was uneventful. As per the decision of oncology committee, there was no need of adjuvant therapy based on histopathological findings. The ultrapotent local corticosteroid therapy (betamethasone dipropionate ointment 0.05%) was prescribed to the patient because of lichen sclerosus. According to the protocols, the patient had gynaecological examination every three to four months for the next two years and after that less often, however lifelong follow-up was recommended.

### 3. Discussion

Evidence shows that there has been striking increase worldwide in the incidence of vSIL and vulvar cancer, among young women. High-risk HPV infection has role in vulvar HSIL development (86.7% cases) and “predisposition” for women in 30 s and 40 s, however it is rare in women under 30 years’ age [7]. The risk factors for vHSIL are linked to HPV-related lesions: multiple partners, early sexual activity, oral contraceptive usage, smoking and immunodeficiency conditions [8]. Our patient history indicates risky sexual behavior and active smoking for almost a decade which are the known risk factors of HPV infection. She had a cervical HPV16 infection, and large cohort study concluded increased vHSIL risk in those women (hazard ratio (HR) = 2.6; 95% confidence interval, 1.2–5.5) compared to HPV negative [9]. Malignant transformation of vHSIL in young women is 5.7%, and that the depressed immunity is a predisposing factor [10]. Most VIN exhibiting women have localized pruritis or lesions that can be confused with condylomas, which also occurred in our case. Vulvar cancer was initially misdiagnosed because of her age and inexperienced gynaecologist. Vulvar cancer diagnosis is not difficult in postmenopausal women with known subjective symptoms, prior diagnosis of high risk HPV types, autoimmune or chronic vulvar disease and visible raised, warty or flat lesions of vulva. It is a challenge to diagnose young women with rare chronic disease in early 20 s. Lichen sclerosus is a chronic inflammatory condition with unknown but probably autoimmune etiology [11]. The true LS prevalence is unknown as it remains underrecognized and undertreated. A study showed 1.7% LS prevalence diagnosed in women with mean age of 52.6 years by the private gynecological practice, where one third was asymptomatic [12]. An inexperienced gynecologist can overlook the reality that an immunologically affected person may develop a disease in whom the molecular milieu has changed and it is not the characteristic of subjects’ age [13]. In our case, it is probable that pathogenetic mechanism that led to invasive cancer in our very young patient is an unrecognized and untreated vHSIL lesion in the chronic inflammatory disease setting, such as lichen sclerosus. Lichen sclerosus has a non-negligible risk (4–6.7%) of vulvar squamous cell cancer, and treatment with ultrapotent topical corticosteroids is thus needed [14, 15].

Efforts have been made in the last twenty years, particularly in younger women, to individualize the patients’ treatment with less radical procedures because of severe post-surgical complications and psychosexual disorders caused by highly deforming operations. In early-stage vulvar cancer patients, the gold standard treatment is surgery (radical wide excision

of tumor with adequate margins) and inguinofemoral lymphadenectomy, or a sentinel node procedure in appropriate patients [16]. Ipsilateral inguinofemoral lymphadenectomy should be performed immediately in patients with unifocal lateral lesions of less than 4 cm, if enlarged lymph nodes are diagnosed preoperatively [16]. According to the current guideline of European Society of Gynecologic Oncology (ESGO), a surgical excision margin of at least 1 cm is recommended, while a narrower margin is acceptable when tumor lies close to midline structures (clitoris, urethra, anus) and preserving their function is desirable [17]. Patients with associated VIN or lichen sclerosus have higher local recurrence risk and require careful and lifelong follow-up [10, 18].

### 4. Conclusions

Healthcare professionals in primary care centers should be sufficiently trained, aware of and familiar with vulvar malignancies in younger women despite their rarity. It is imperative to diagnose the patients at early stage and refer to tertiary center for multi-dimensional treatments by gynecologists, oncologists and pathologists. Early diagnosis can improve outcomes in vulvar cancer via reducing the morbidity and mortality. The individualized surgical treatment is the best strategy for patients at present.

### ABBREVIATIONS

HPV, human papillomavirus; hrHPV, high risk human papillomavirus; LS, lichen sclerosus; vSIL, vulvar squamous intraepithelial lesions; vHSIL, vulvar high grade squamous intraepithelial lesions; uVIN, usual type vulvar intraepithelial neoplasia; dVIN, differentiated vulvar intraepithelial neoplasia; PET-CT, positron emission tomography-computed tomography; NILM, negative for intraepithelial lesion or malignancy; MRI, magnetic resonance imaging; FIGO, The International Federation of Gynecology and Obstetrics; ESGO, The European Society of Gynecologic Oncology.

### AVAILABILITY OF DATA AND MATERIALS

Not applicable.

### AUTHOR CONTRIBUTIONS

MP—designed the research study and revised the draft; performed pathological analysis. MS—oversaw medical photography. LJMS—advised on manuscript development. BB and AK—wrote the manuscript. BB—was responsible for submitting manuscript. All authors contributed to editorial changes in the manuscript. All authors read and approved the final manuscript.

### ETHICS APPROVAL AND CONSENT TO PARTICIPATE

The patient gave informed consent prior to her inclusion in case report. The case report was exempted from requiring ethics

approval for being a review of clinical practice outcome. This was approved by The Ethics Review Committee of Clinic for gynecology and obstetrics in Novi Sad 00-6/342.

## ACKNOWLEDGMENT

We express gratitude to those who helped in manuscript writing.

## FUNDING

This research received no external funding.

## CONFLICT OF INTEREST

The authors declare no conflict of interest.

## REFERENCES

- [1] Sung H, Ferlay J, Siegel RL, Laversanne M, Soerjomataram I, Jemal A, *et al.* Global cancer statistics 2020: GLOBOCAN estimates of incidence and mortality worldwide for 36 cancers in 185 countries. *CA: A Cancer Journal for Clinicians*. 2021; 71: 209–249.
- [2] Butt JL, Botha MH. Vulvar cancer is not a disease of the elderly: treatment and outcome at a tertiary referral centre in South Africa. *South African Medical Journal*. 2017; 107: 1000–1004.
- [3] Hinten F, Molijn A, Eckhardt L, Massuger LFAG, Quint W, Bult P, *et al.* Vulvar cancer: two pathways with different localization and prognosis. *Gynecologic Oncology*. 2018; 149: 310–317.
- [4] Bornstein J, Bogliatto F, Haefner HK, Stockdale CK, Preti M, Bohl TG, *et al.* The 2015 international society for the study of vulvovaginal disease (ISSVD) terminology of vulvar squamous intraepithelial lesions. *Obstetrics and Gynecology*. 2016; 127: 264–268.
- [5] Buchanan T, Mutch D. Squamous cell carcinoma of the vulva: a review of present management and future considerations. *Expert Review of Anticancer Therapy*. 2019; 19: 43–50.
- [6] Olawaiye AB, Cotler J, Cuello MA, Bhatla N, Okamoto A, Wilailak S, *et al.* FIGO staging for carcinoma of the vulva: 2021 revision. *International Journal of Gynaecology and Obstetrics*. 2021; 155: 43–47.
- [7] de Sanjosé S, Alemany L, Ordi J, Tous S, Alejo M, Bigby SM, *et al.* Worldwide human papillomavirus genotype attribution in over 2000 cases of intraepithelial and invasive lesions of the vulva. *European Journal of Cancer*. 2013; 49: 3450–3461.
- [8] Brinton LA, Thistle JE, Liao LM, Trabert B. Epidemiology of vulvar neoplasia in the NIH-AARP study. *Gynecologic Oncology*. 2017; 145: 298–304.
- [9] Bertoli HK, Thomsen LT, Iftner T, Dehlendorff C, Kjær SK. Risk of vulvar, vaginal and anal high-grade intraepithelial neoplasia and cancer according to cervical human papillomavirus (HPV) status: a population-based prospective cohort study. *Gynecologic Oncology*. 2020; 157: 456–462.
- [10] van de Nieuwenhof HP, Massuger LFAG, van der Avoort IAM, Bekkers RLM, Casparie M, Abma W, *et al.* Vulvar squamous cell carcinoma development after diagnosis of VIN increases with age. *European Journal of Cancer*. 2009; 45: 851–856.
- [11] Tran DA, Tan X, Macri CJ, Goldstein AT, Fu SW. Lichen sclerosus: an autoimmunopathogenic and genomic enigma with emerging genetic and immune targets. *International Journal of Biological Sciences*. 2019; 15: 1429–1439.
- [12] Goldstein AT, Marinoff SC, Christopher K, Srodon M. Prevalence of vulvar lichen sclerosus in a general gynecology practice. *The Journal of Reproductive Medicine*. 2005; 50: 477–80.
- [13] Di Saia PJ, Creasman WT. Invasive cancer of the vulva. In Di Saia PJ, Creasman WT (eds.) *Clinical gynecologic oncology* (pp. 212–241). 6th edn. Mosby: St.Louis. 2002.
- [14] Bleeker MCG, Visser PJ, Overbeek LIH, van Beurden M, Berkhof J. Lichen sclerosus: incidence and risk of vulvar squamous cell carcinoma. *Cancer Epidemiology, Biomarkers & Prevention*. 2016; 25: 1224–1230.
- [15] Lewis FM, Tatnall FM, Velangi SS, Bunker CB, Kumar A, Brackenbury F, *et al.* British association of dermatologists guidelines for the management of lichen sclerosus 2018. *The British Journal of Dermatology*. 2018; 178: 823–824.
- [16] Dellinger TH, Hakim AA, Lee SJ, Wakabayashi MT, Morgan RJ, Han ES. Surgical management of vulvar cancer. *Journal of the National Comprehensive Cancer Network*. 2017; 15: 121–128.
- [17] Oonk MHM, Planchamp F, Baldwin P, Bidzinski M, Brännström M, Landoni F, *et al.* European society of gynaecological oncology guidelines for the management of patients with vulvar cancer. *International Journal of Gynecologic Cancer*. 2017; 27: 832–837.
- [18] Micheletti L, Preti M, Radici G, Boveri S, Di Pumpo O, Privitera SS, *et al.* Vulvar lichen sclerosus and neoplastic transformation. *Journal of Lower Genital Tract Disease*. 2016; 20: 180–183.

**How to cite this article:** Miloš Pantelić, Branislava Baturan, Marko Stojić, Ljiljana Mladenović-Segedi, Milana Panjković, Anita Krsman. Vulvar cancer in young woman—case report. *European Journal of Gynaecological Oncology*. 2024; 45(5): 193-196. doi: 10.22514/ejgo.2023.070.